

LYNNEJE Case: CLII with anterior open bite, unilateral X-bite; mandibular shift to the right ;
Maxillary: **lack of 14 mm of space for the cuspids**
Treatment using the thermal activated NiTi transpalatal expander, wires, NiTi O-C springs, elastics



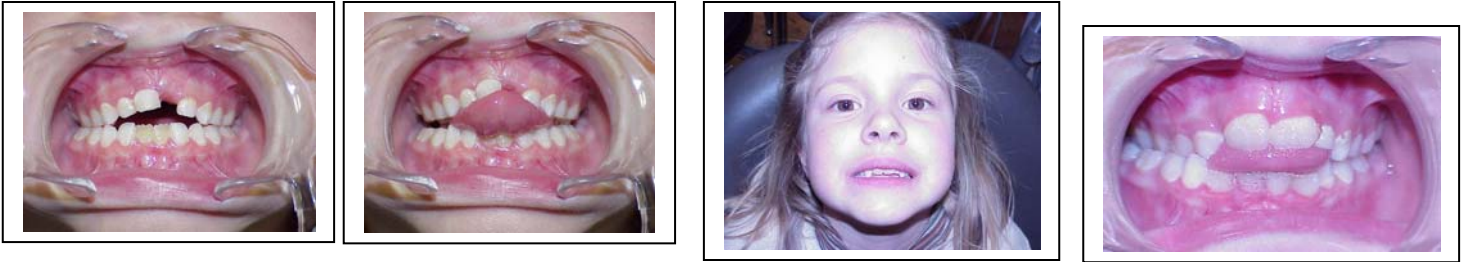

2nd month ---X-bite and lack of space for the cuspids



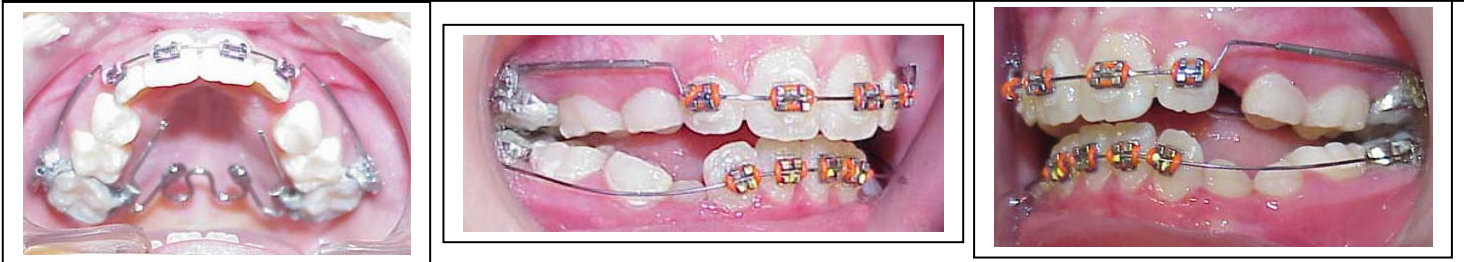

6th month - X-bite is jumped; space for cuspids regained ; open bite is resolved



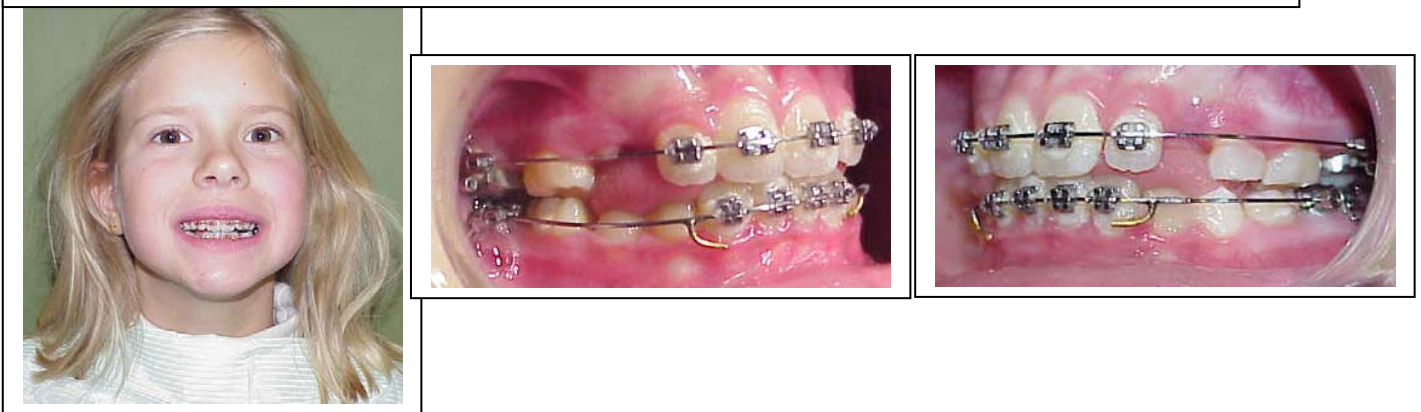

Day of braces removal; impressions take for "Wrap-around Hawley retainers"

